TMJ Flash Cards

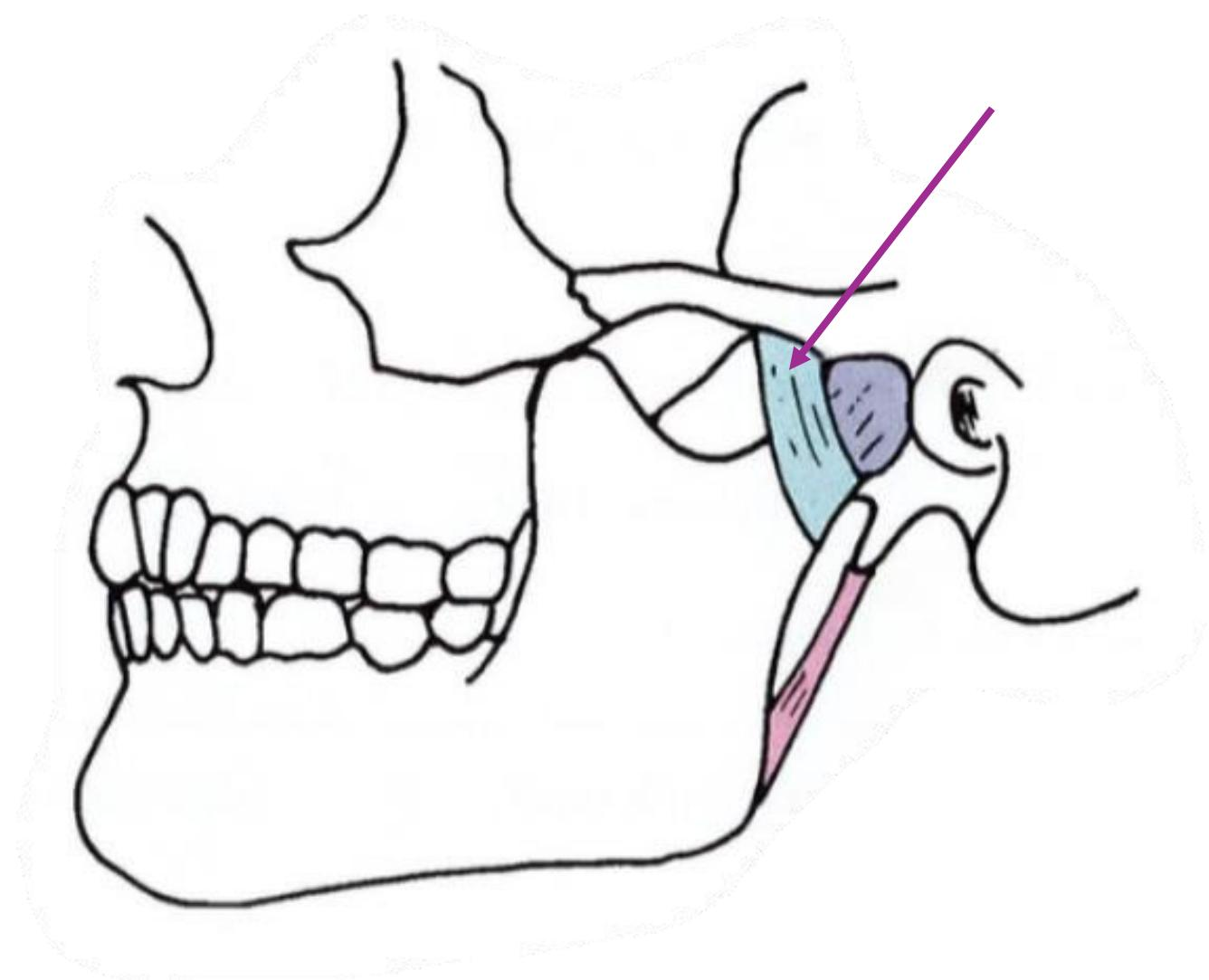

Temporomandibular Joint Ligament

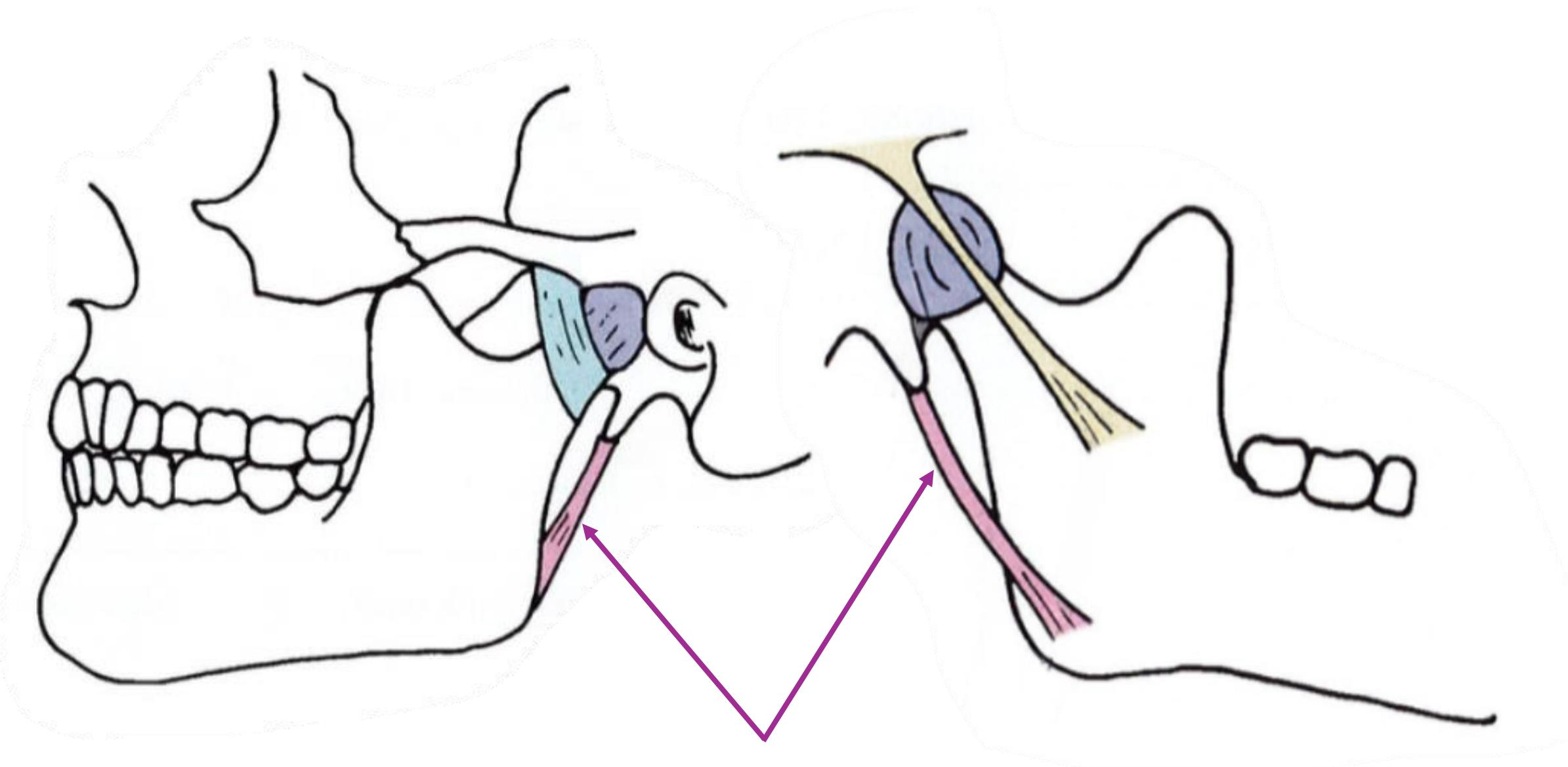

Stylomandibular Ligament

Medial View



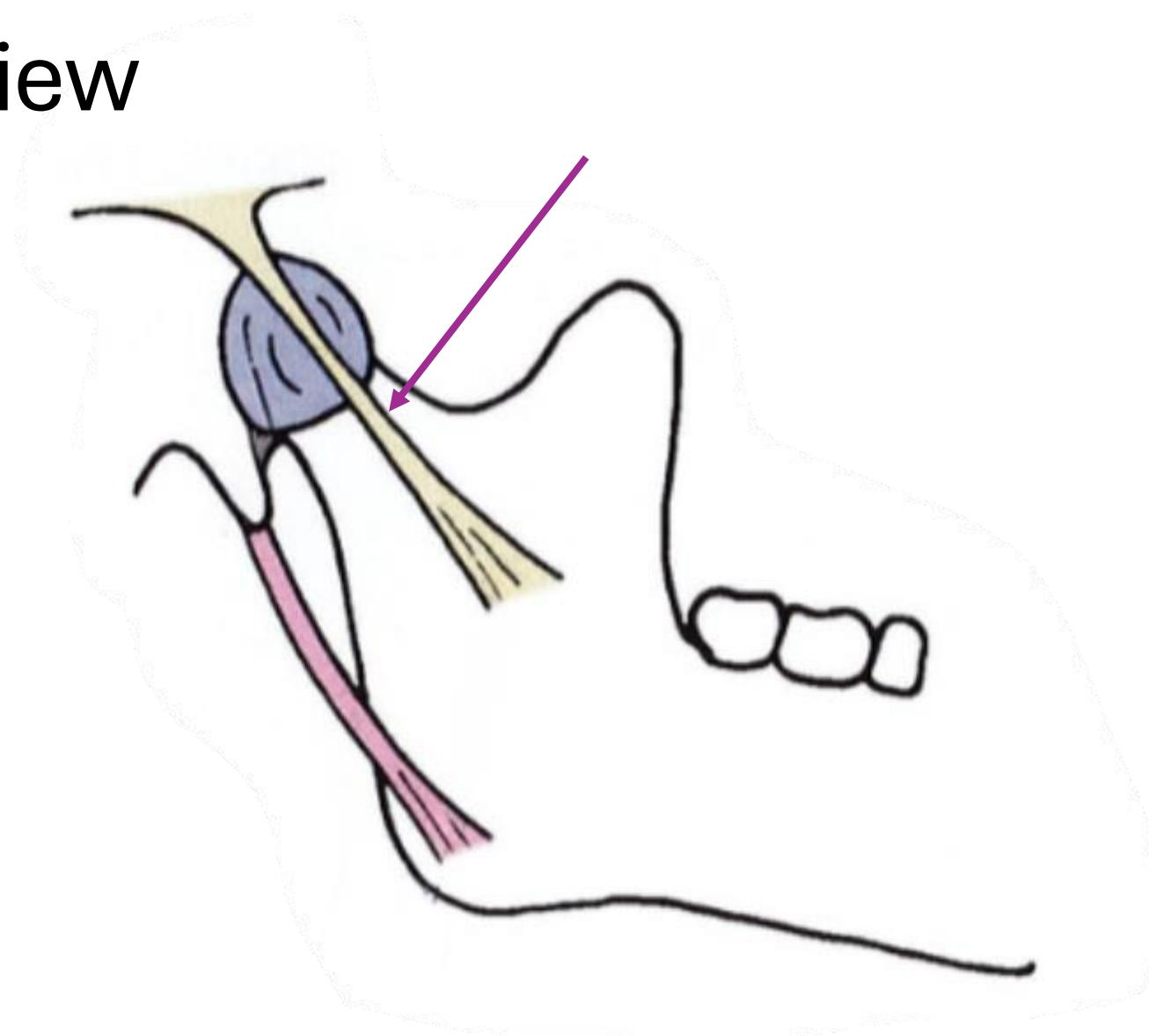

Sphenomandibular Ligament



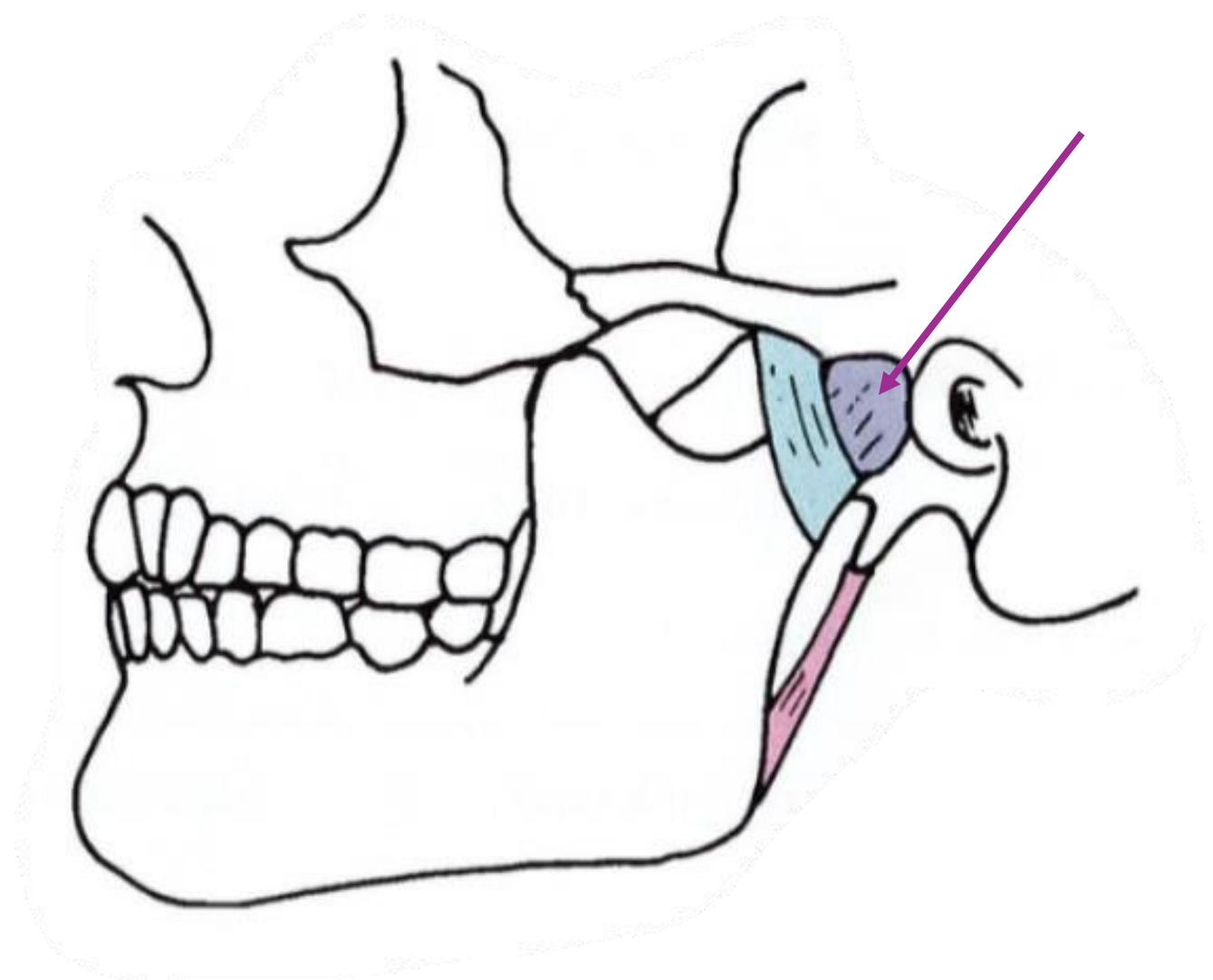

Capsule



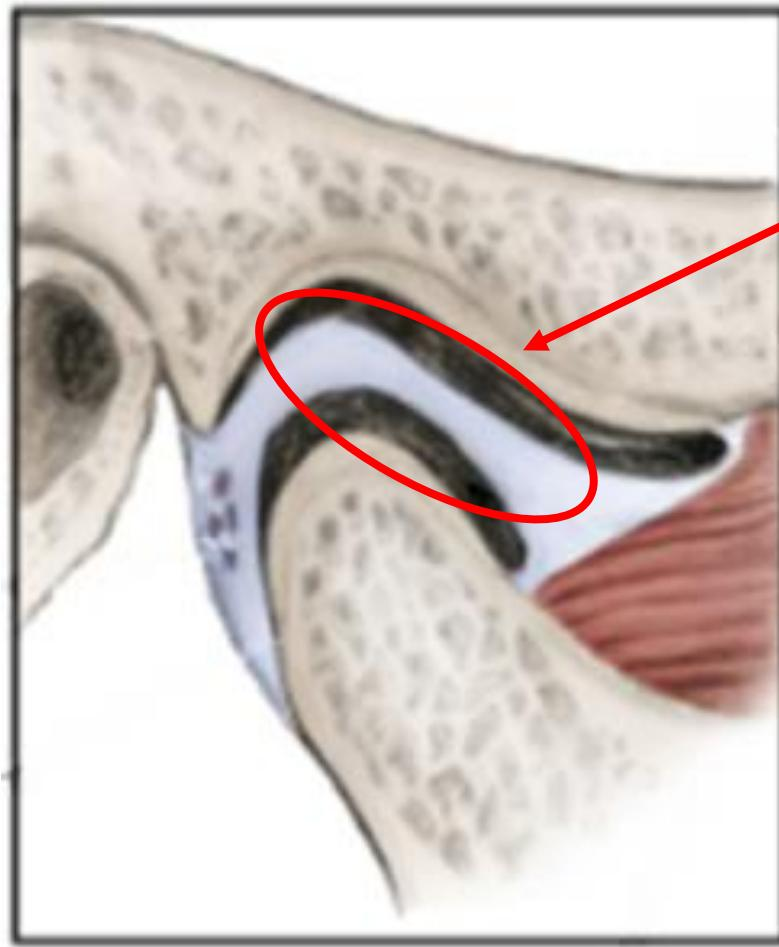

Articular disc



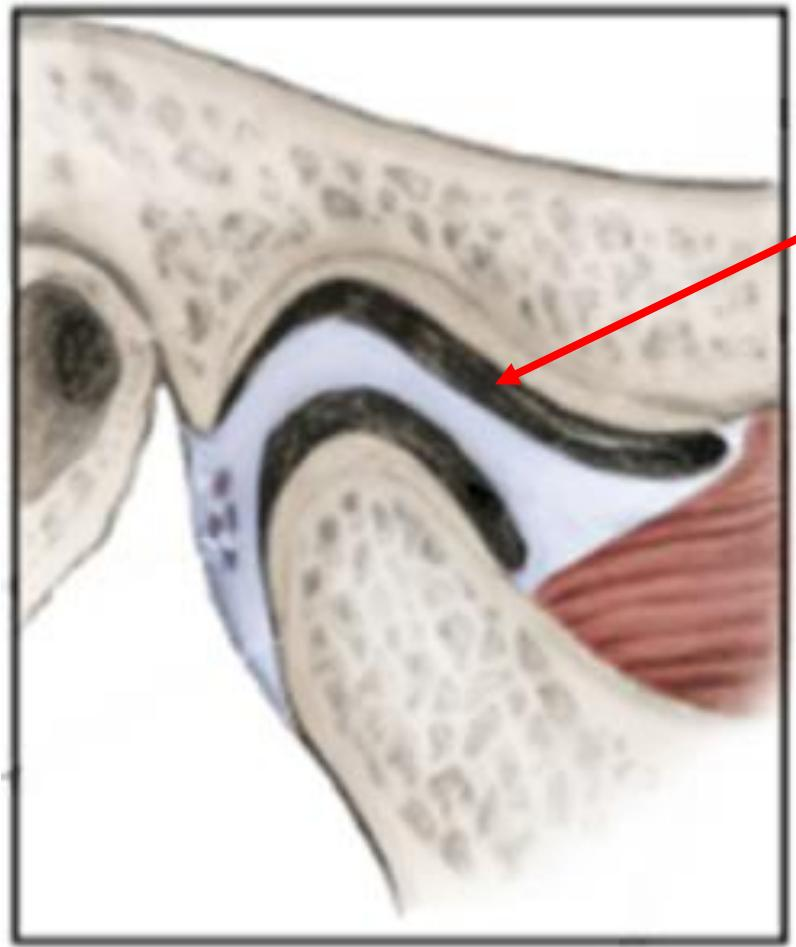

Upper synovial cavity



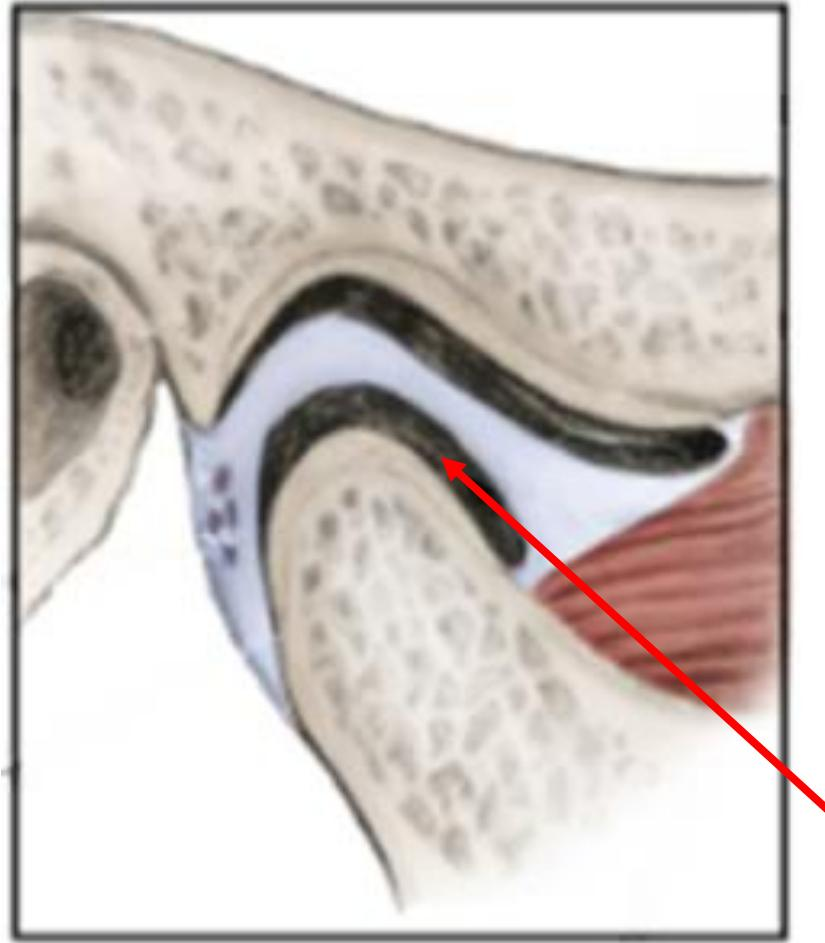

Lower synovial cavity



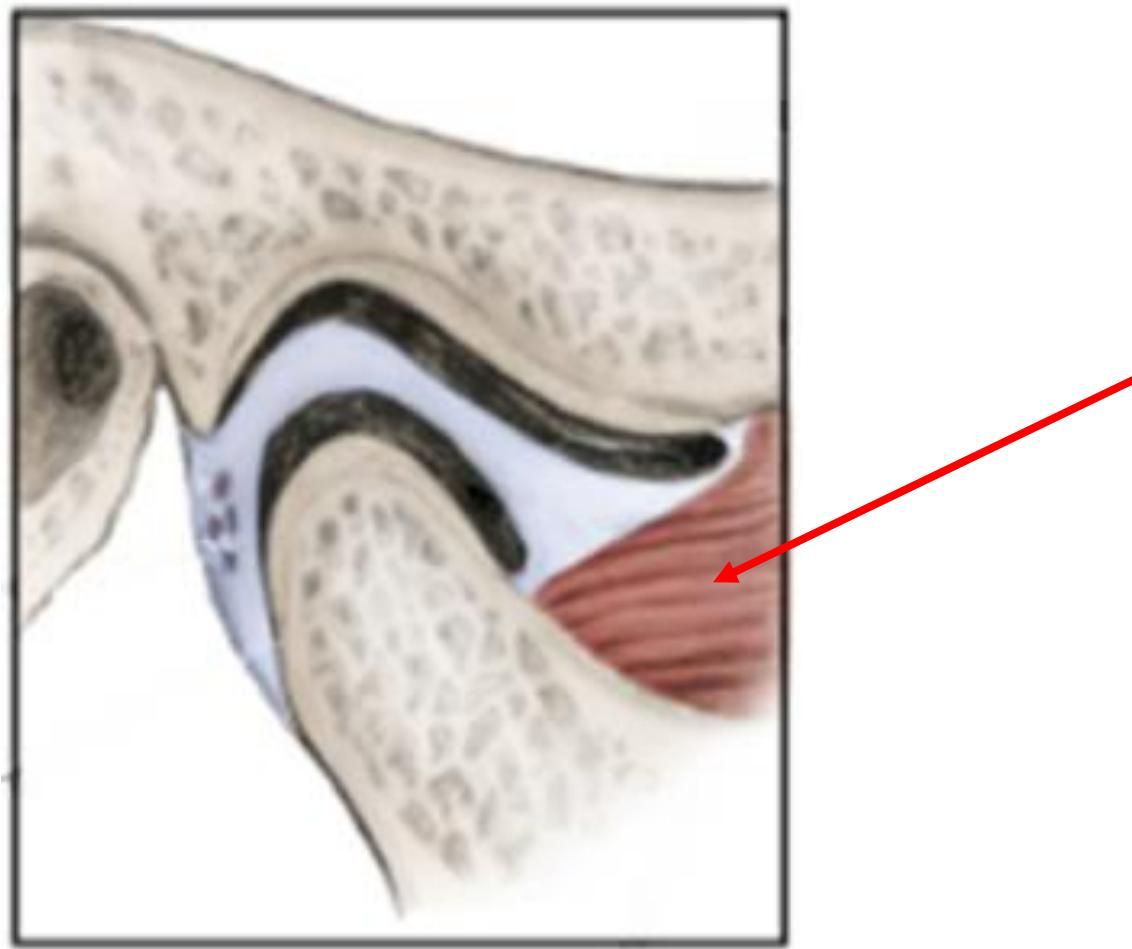

Lateral pterygoid muscle



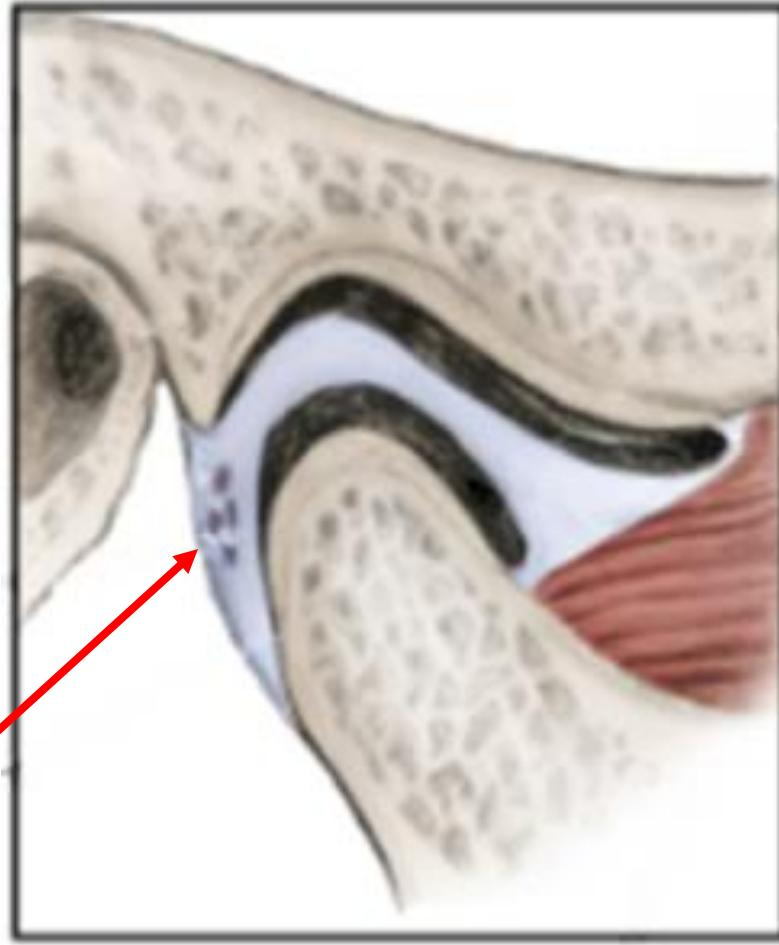

Area where blood vessels and
nerves enter the joint

Posterior